

V.F., 43 year old white female with MS.

Paralyzed from the chest down with a Stage 3 Pressure Ulcer.

*The patient is a 43 year-old white female, with progressive MS, paralyzed from the chest down. 1/2 packet (.5 gram) was used on the patient's Stage 3 pressure ulcer daily until complete healing occurred.*



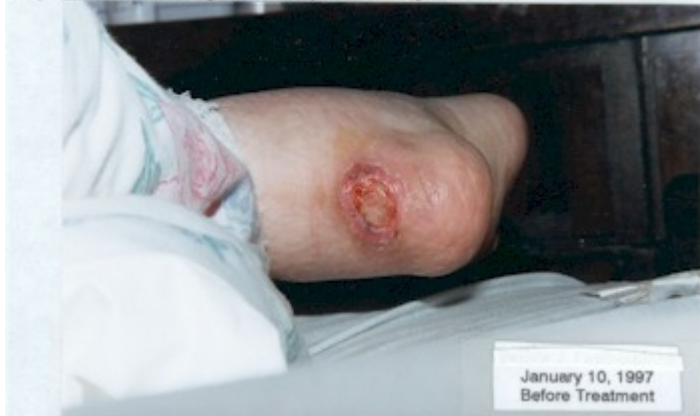

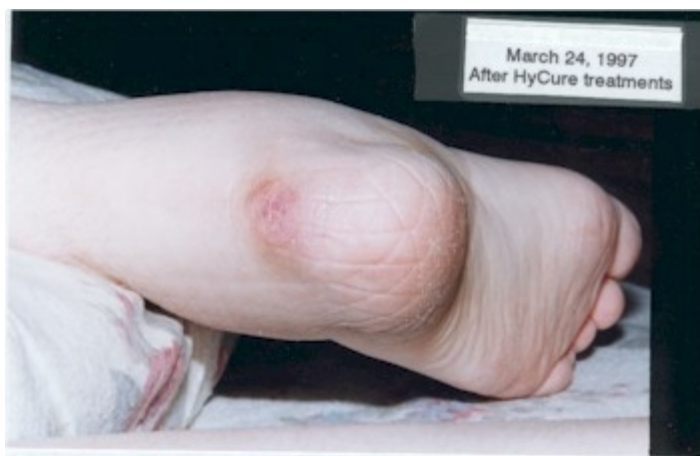

*Photos by David Featherstone, Emmaus, PA*